

Preferred Prep Guide

Anterior

Chairside Preparation Guide

Full-Coverage Restorations

ANTERIOR CROWN PREPARATION

Butt joint margin I.0-mm reduction at gingival margin Butt joint margin I.5-mm lingual contact clearance to 1.5-mm facial reduction I.5-mm to 2.0-mm incisal reduction Football-shaped finishing bur

3-Unit Bridge Restorations

3-UNIT BRIDGE PREPARATION

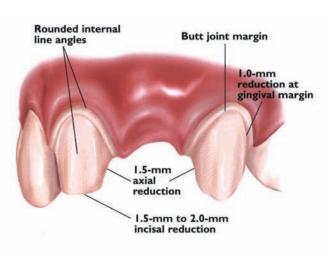

Veneers

VENEER PREPARATION

medium grit, round-ended, diamond bur is used to remove a uniform thickness of facial enamel by joining the depth-cut grooves.

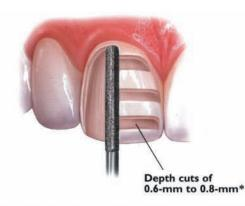

INCISAL PREPARATION

The diamond bur is angled to bevel back the incisal edge.

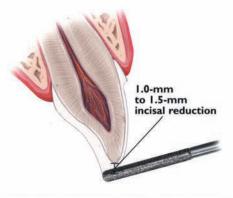

CHAMFER MARGINS

Correct preparation of the chamfer margins interproximally allows the appropriate bulk of porcelain.

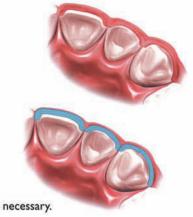

*Please note: For additional masking capabilities and/or layering techniques, further reduction may be necessary. Contact your laboratory for further information.